De huid, ons grootste orgaan

Dr Van Holder

Inleiding

- Plastische, reconstructieve en esthetische chirurgie
- Reconstructieve ladder



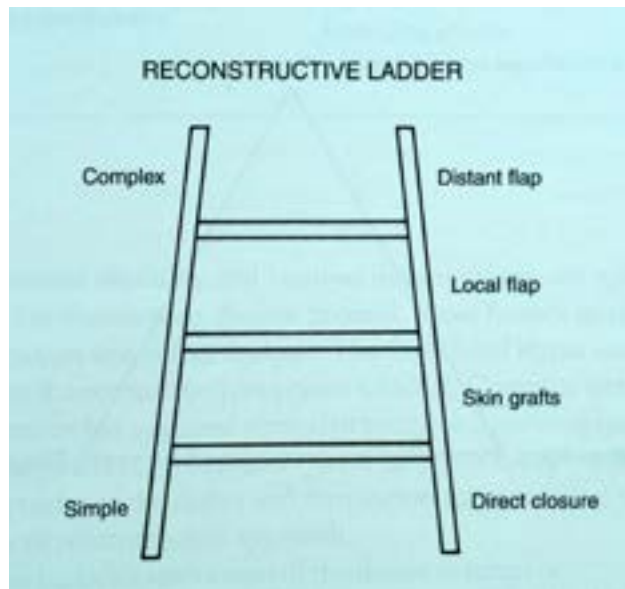

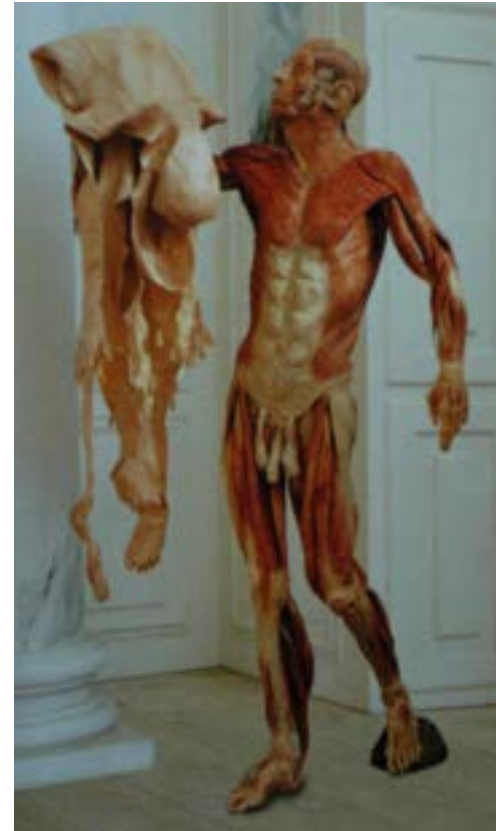

Closure of skin defects



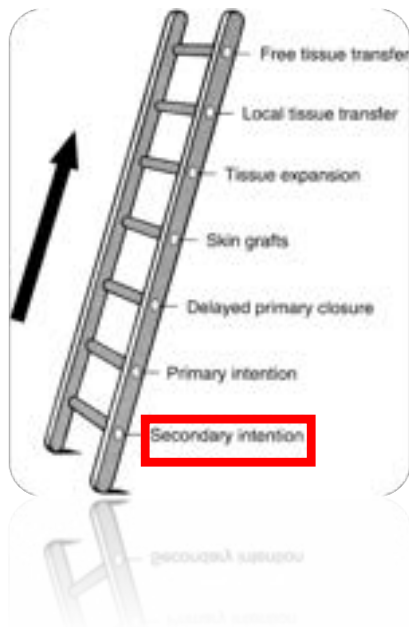

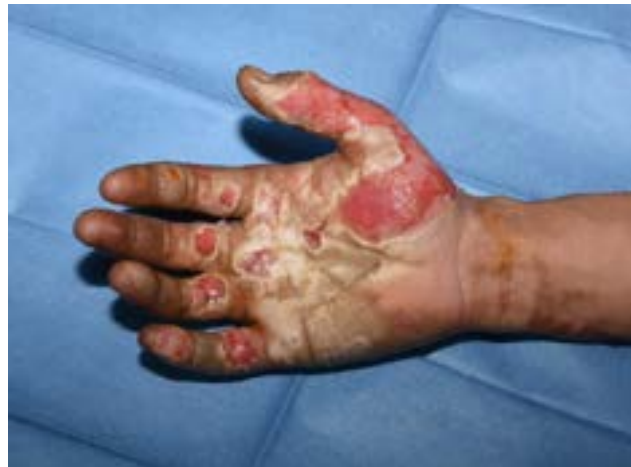

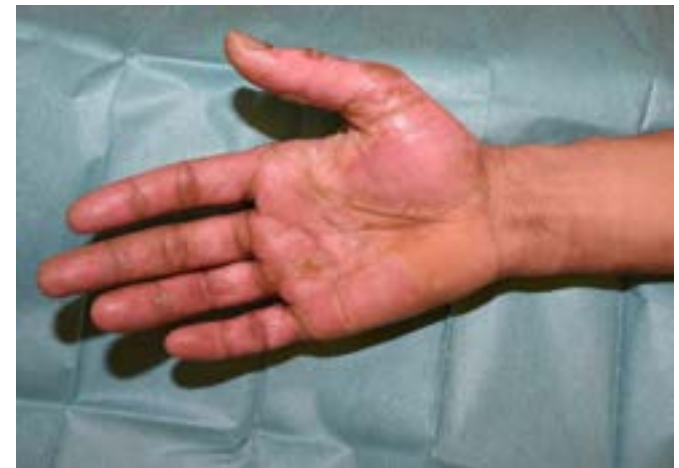

Closure of skin defects



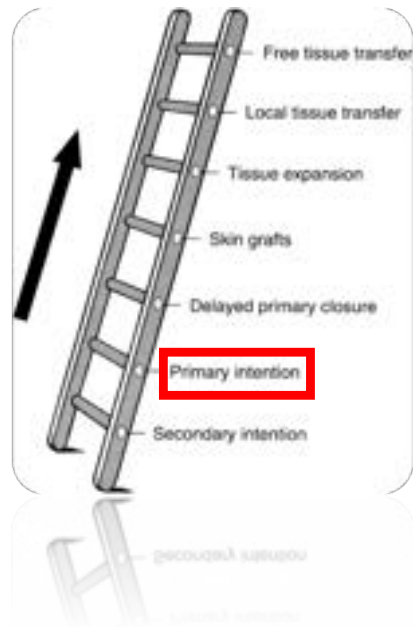

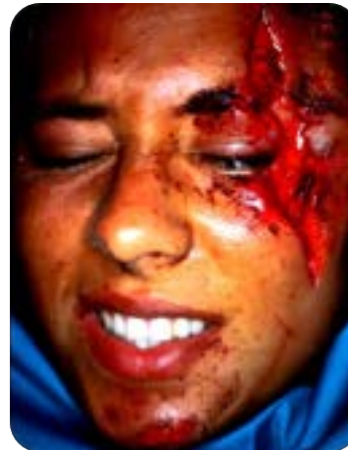

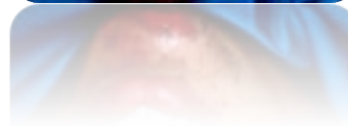

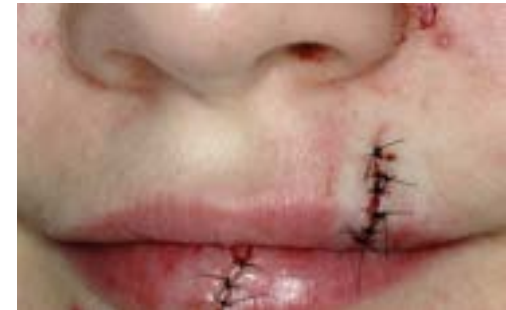

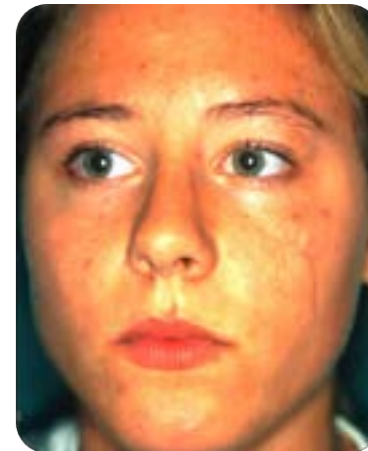

Closure of skin defects



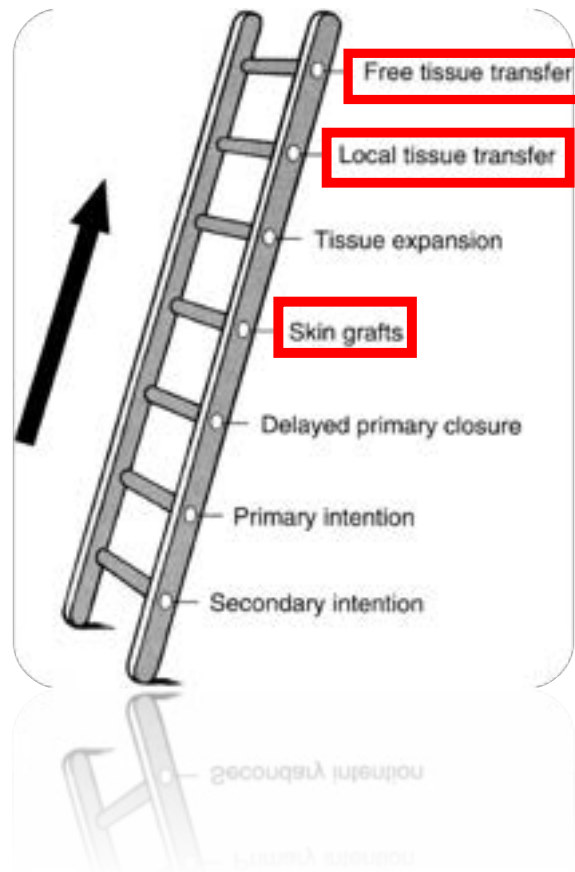

Hoe worden weefsels getransplanteerd?

1. Als vrij transplant
= ENT
2. Als gesteeld transplant
= GESTEELDE FLAP
3. Als vrij transplant met
microsutura der bloedvaten
= VRIJE FLAP

Hoe worden weefsels getransplanteerd?

1. Als vrij transplant = **ENT**

- Partiële dikte huident (**STG**)
schaafwonde
- Volle dikte huident (**FTG**)
resectie+ sutuur

Split Thickness Huidgreffe (STG)



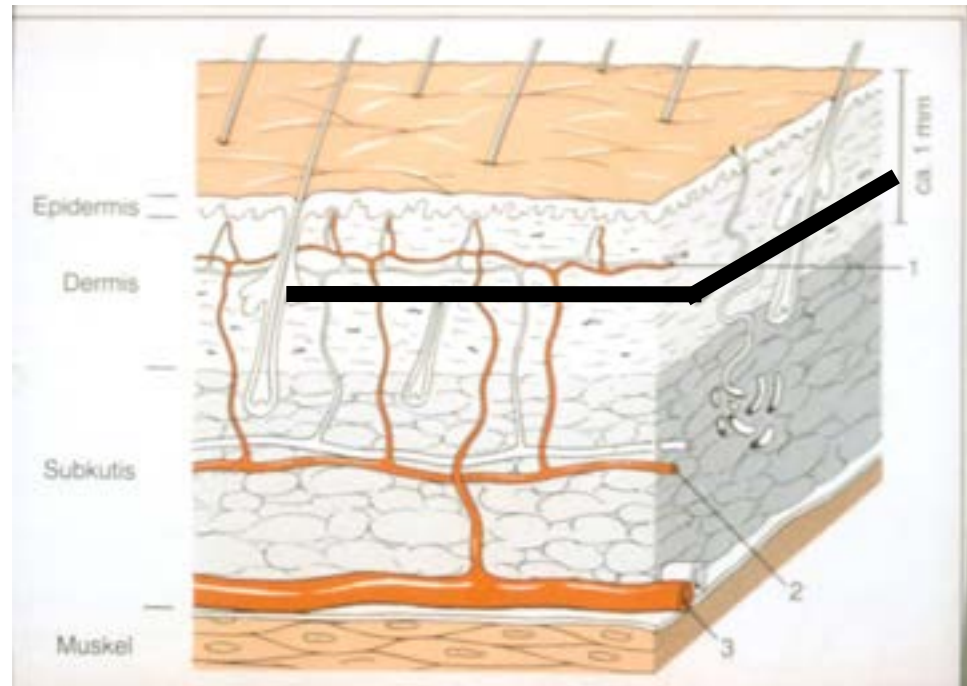

Split thickness skin graft





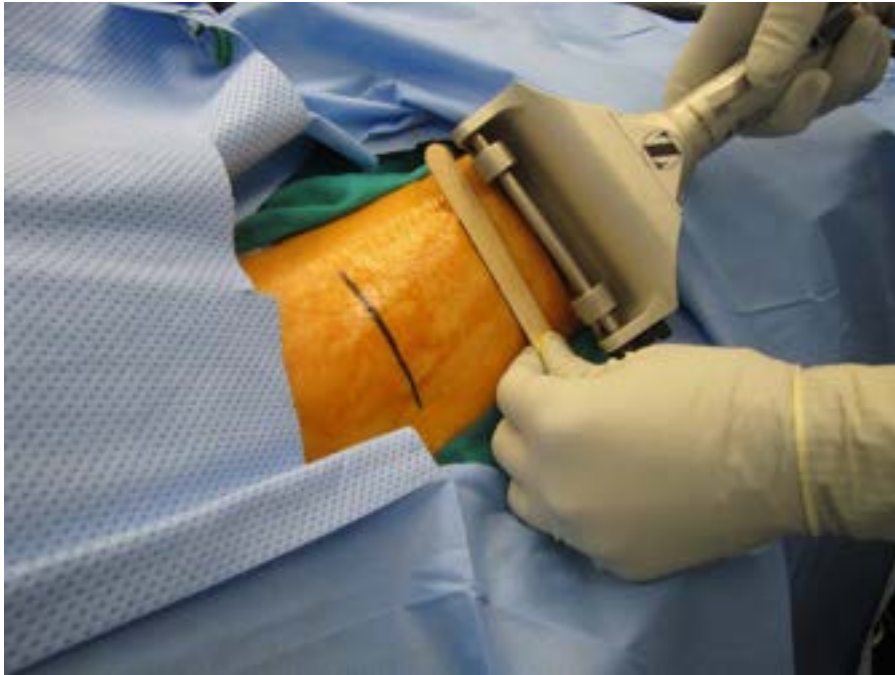

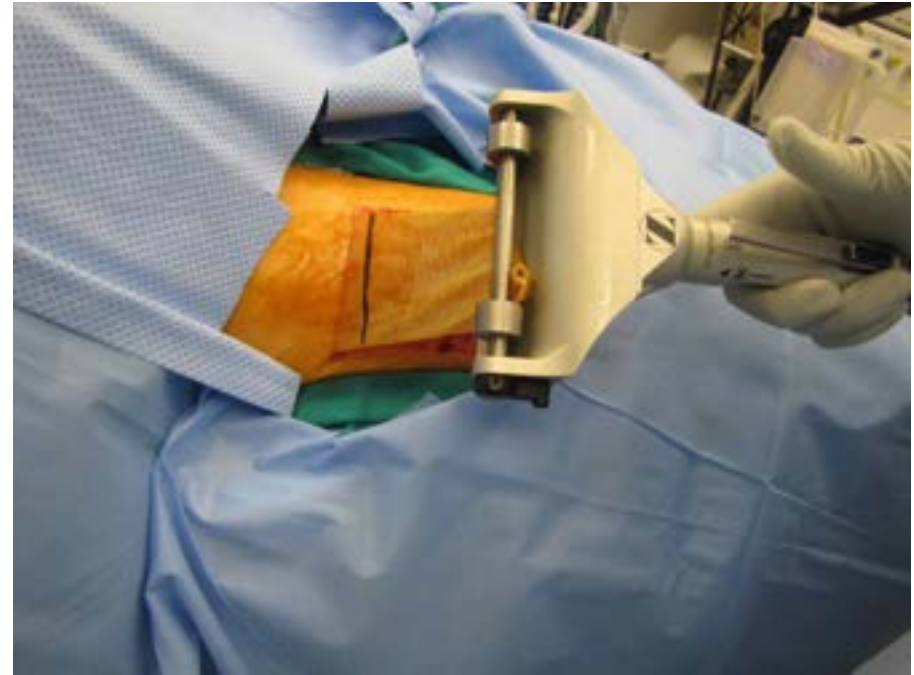

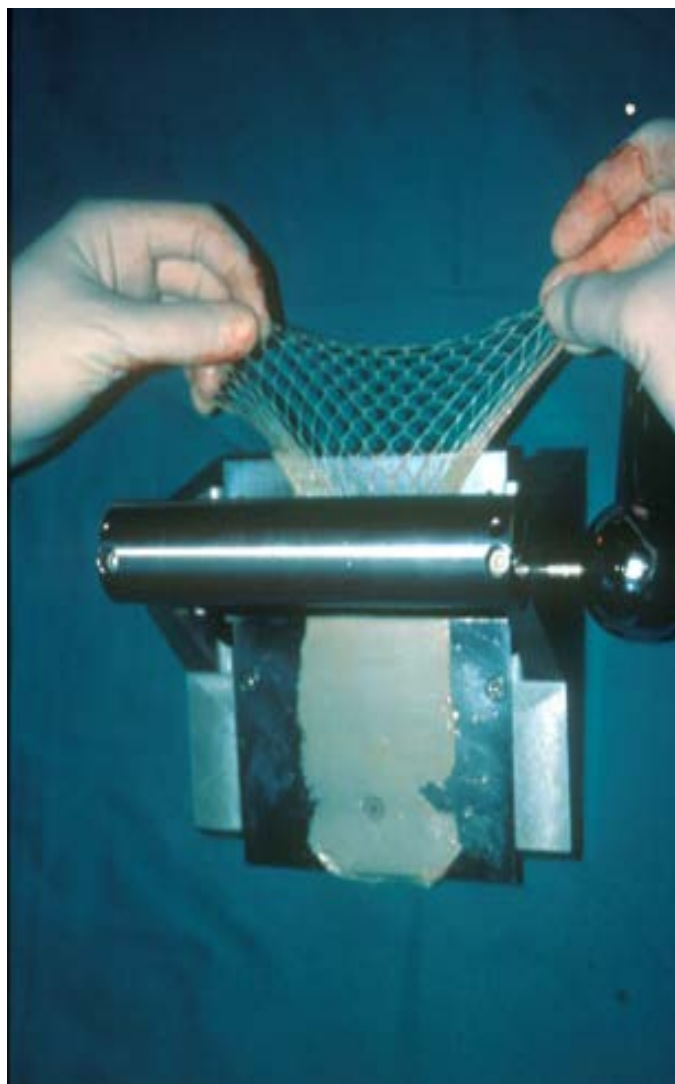

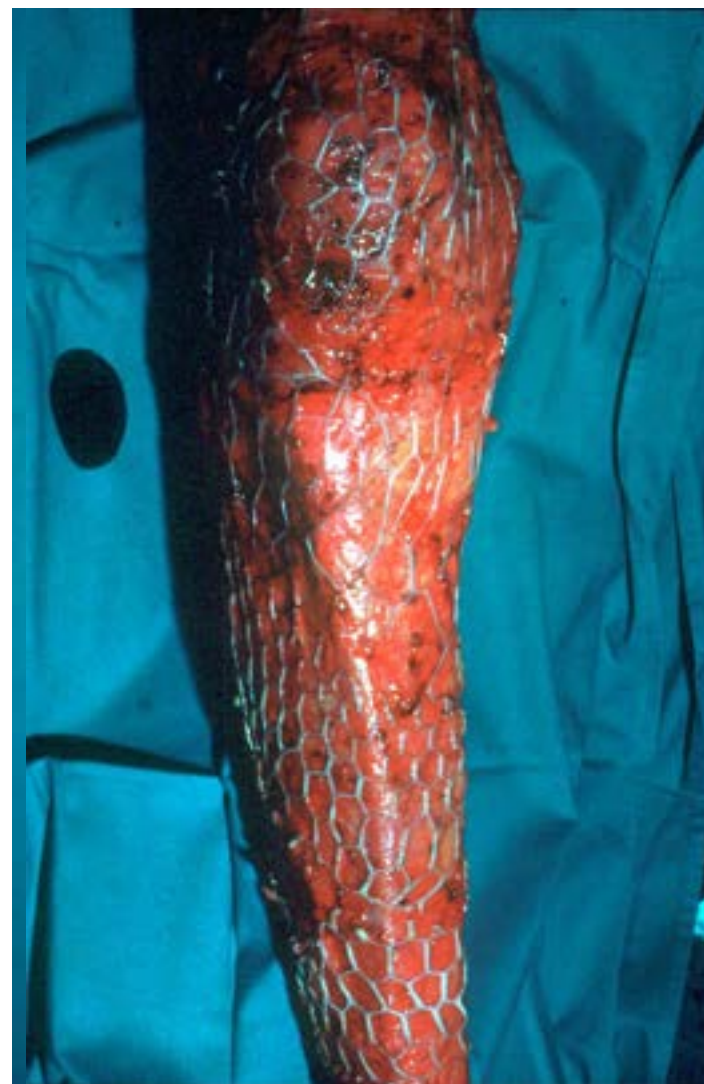

Full sheet Split skin grafts



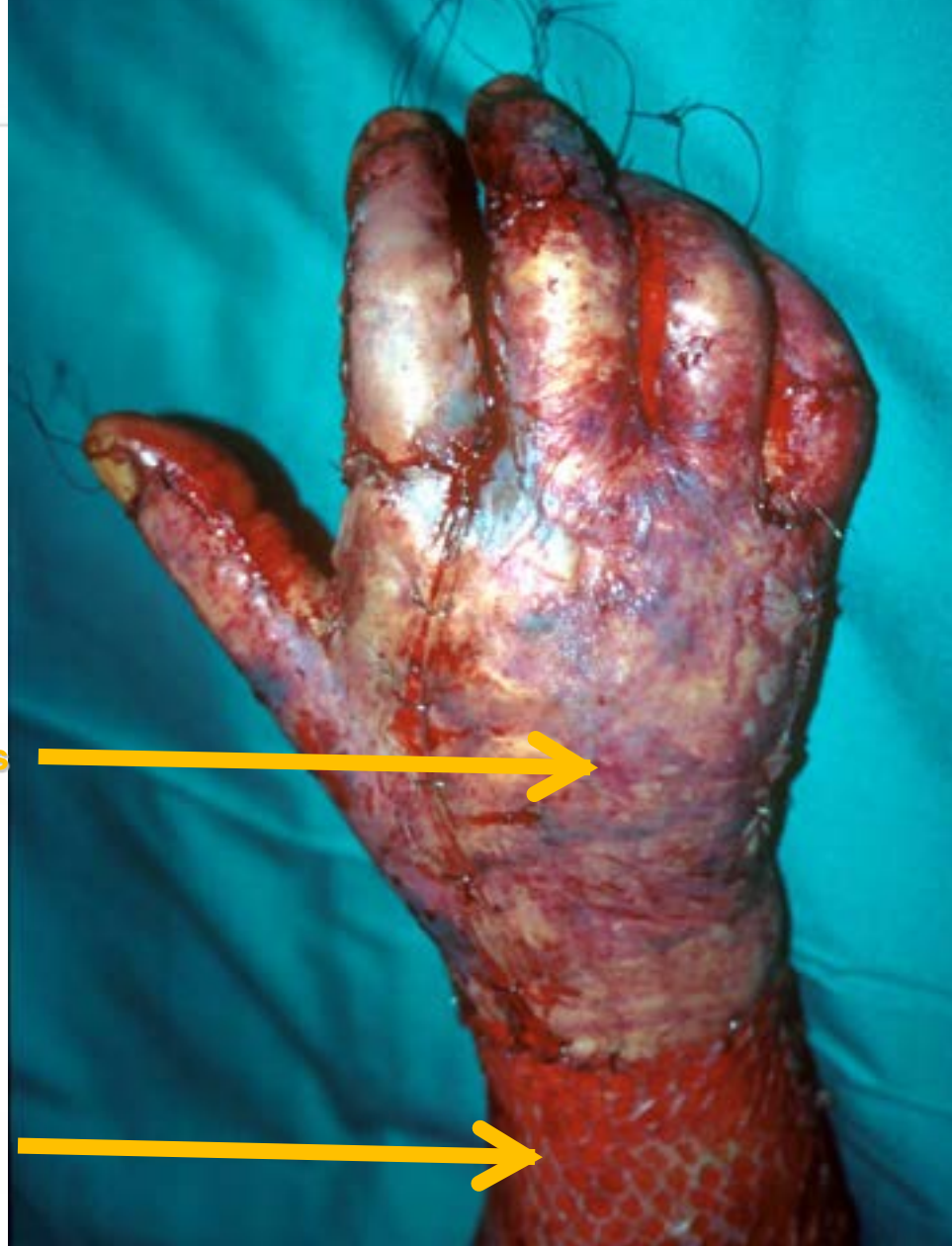

Meshed Split skin grafts







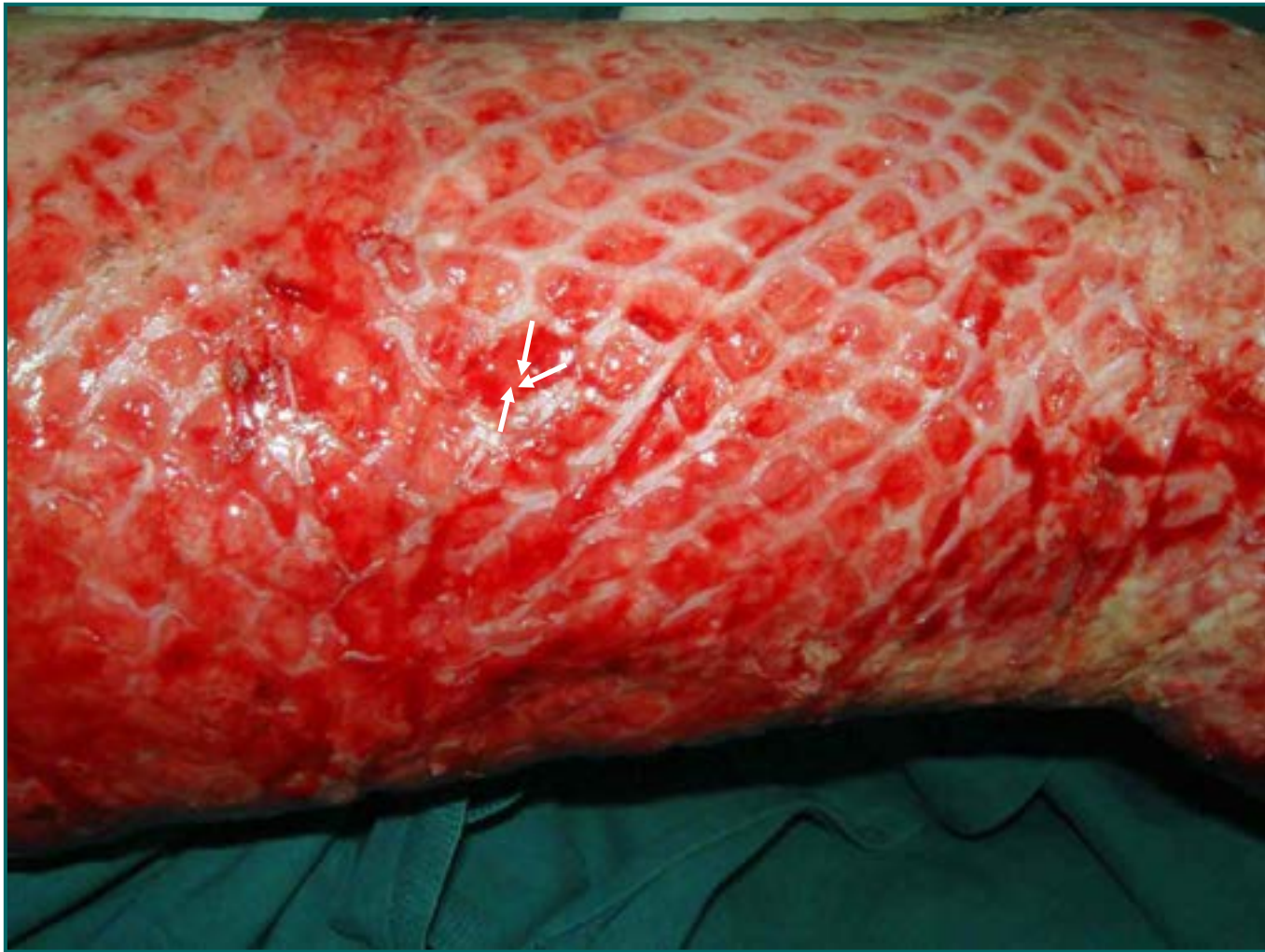

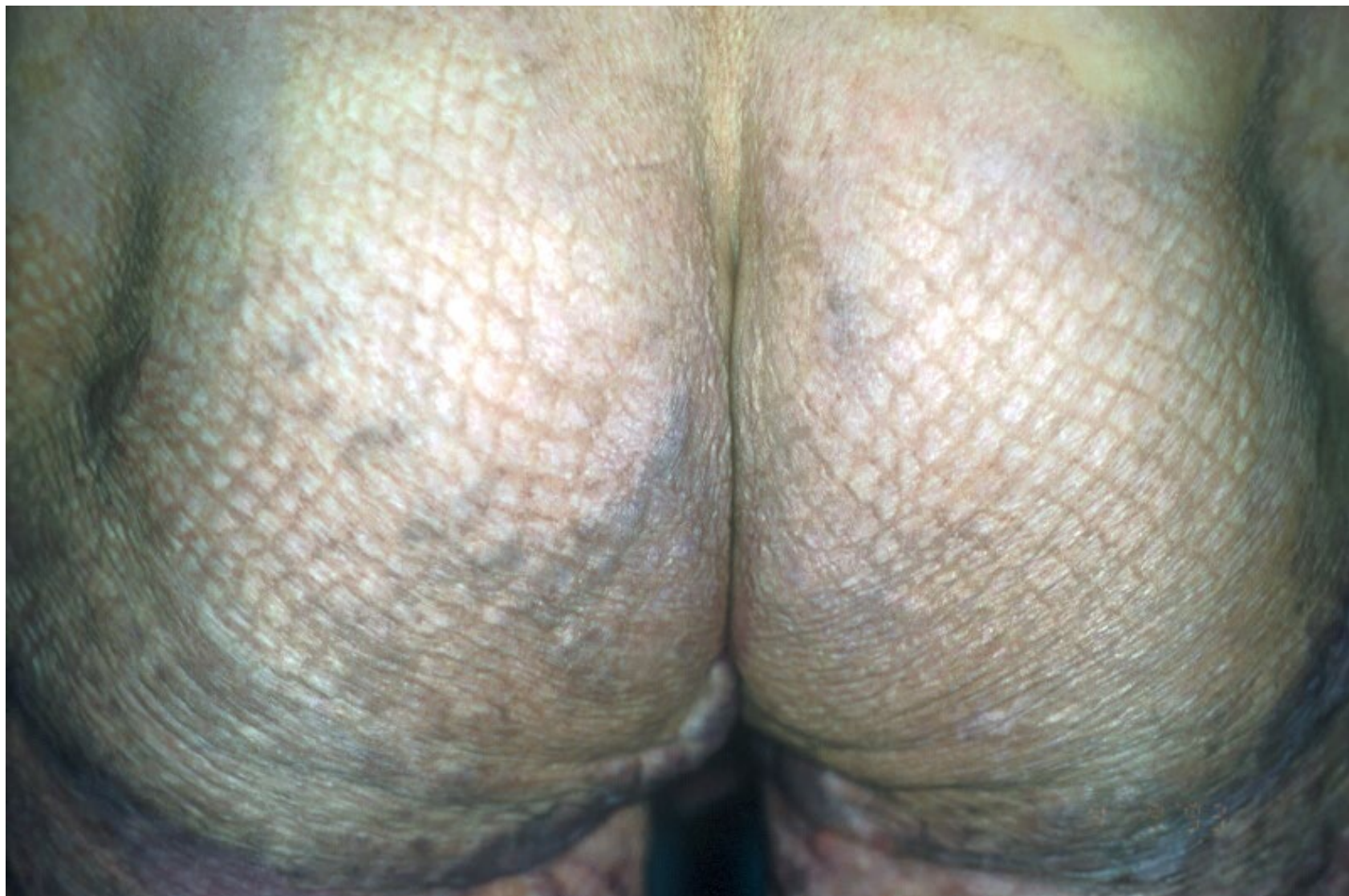

Full thickness Huidgreffe (FTG)









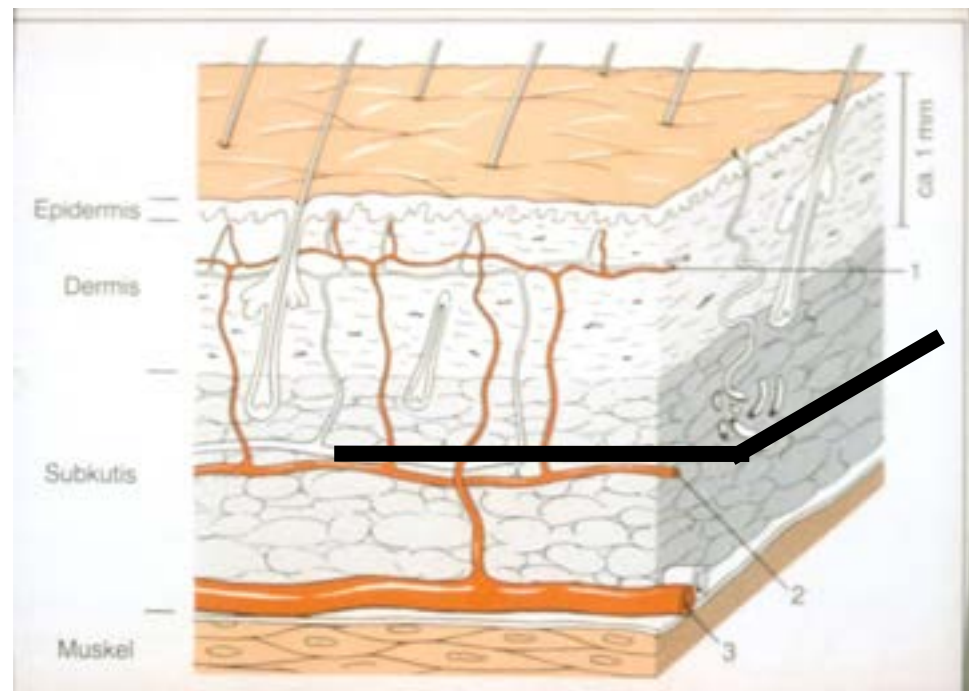

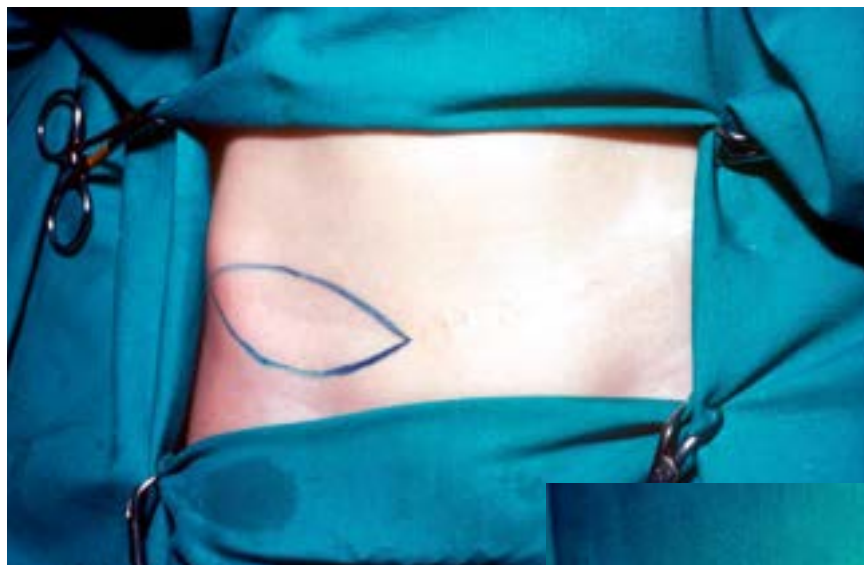

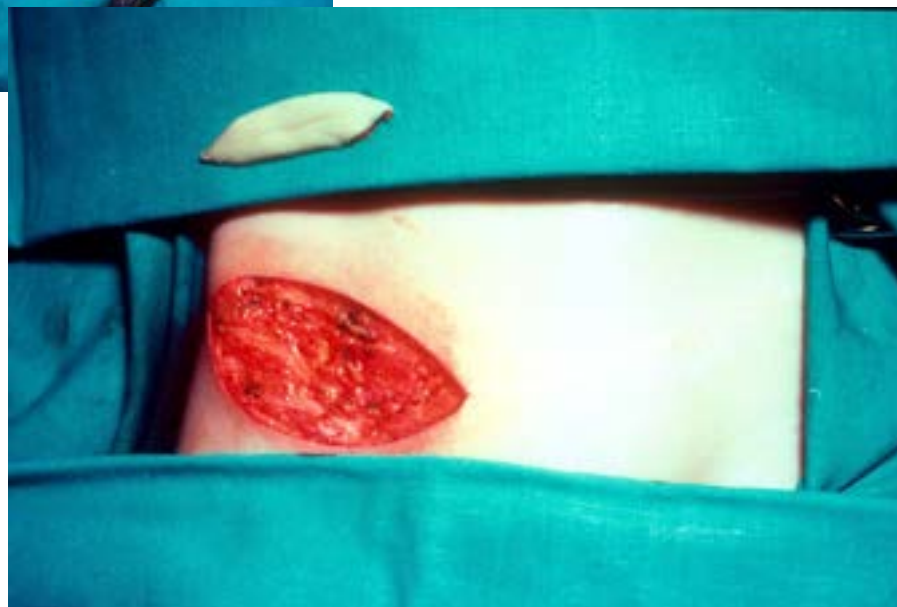

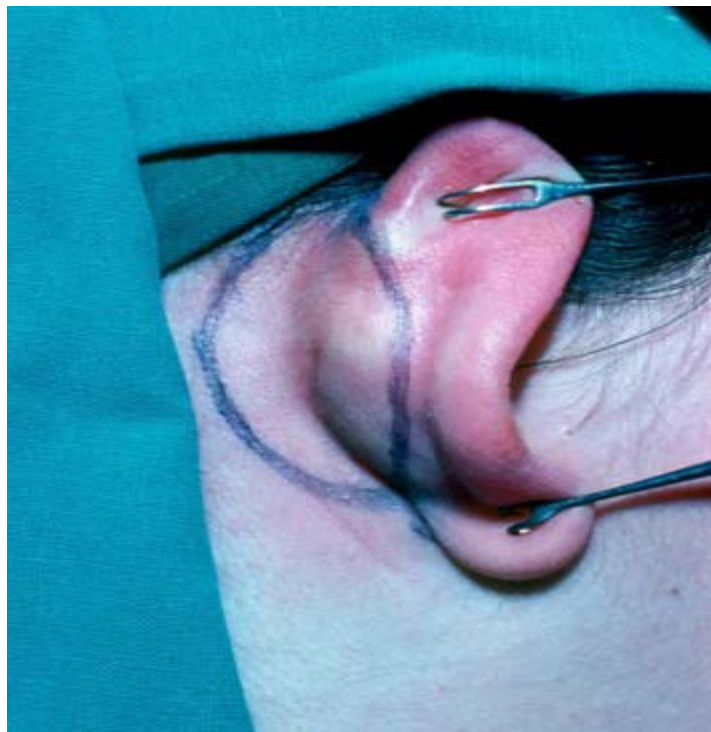

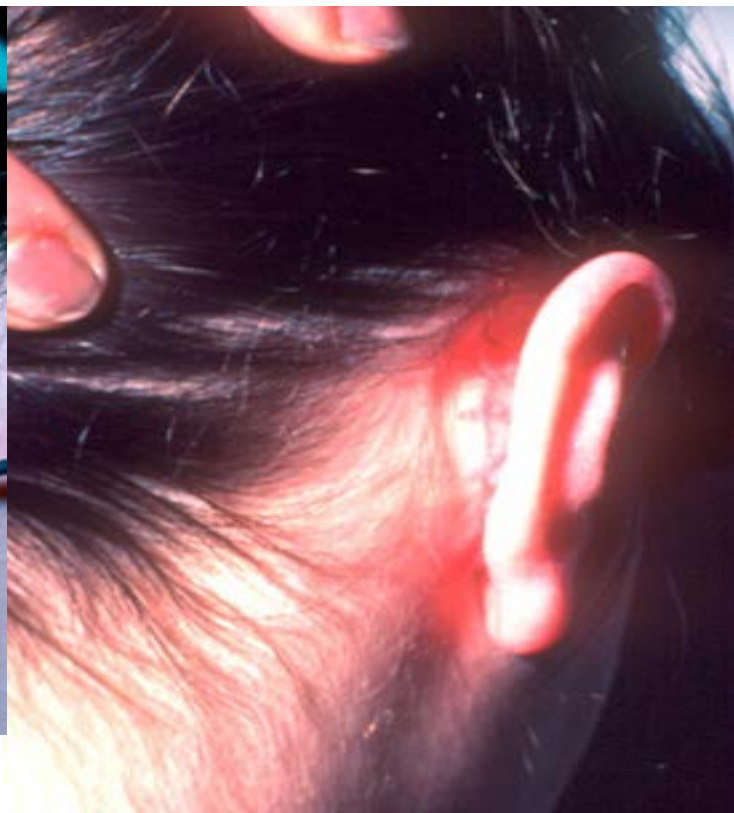

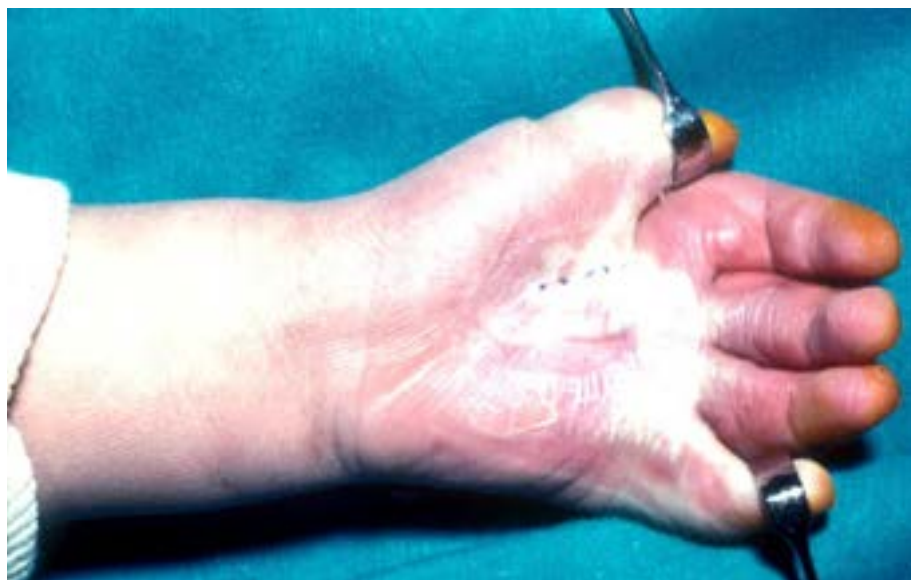

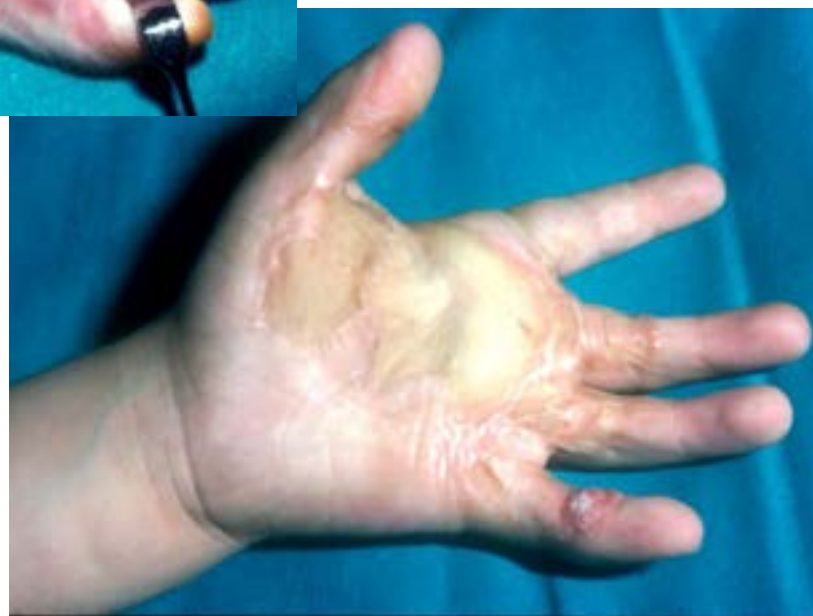

Hoe worden weefsels getransplanteerd?

2. Als gesteeld transplant

= GESTEELDE FLAP

- Huidflap (random/axial)

WILLEKEURIGE FLAPPEN

- Rotatieflap

rotatieflap









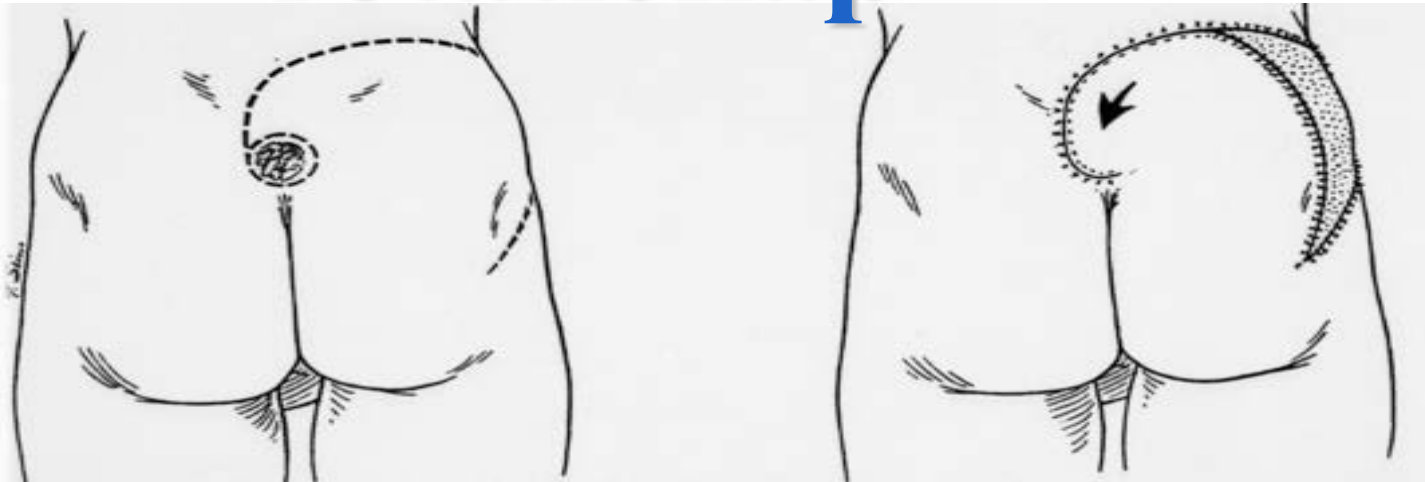

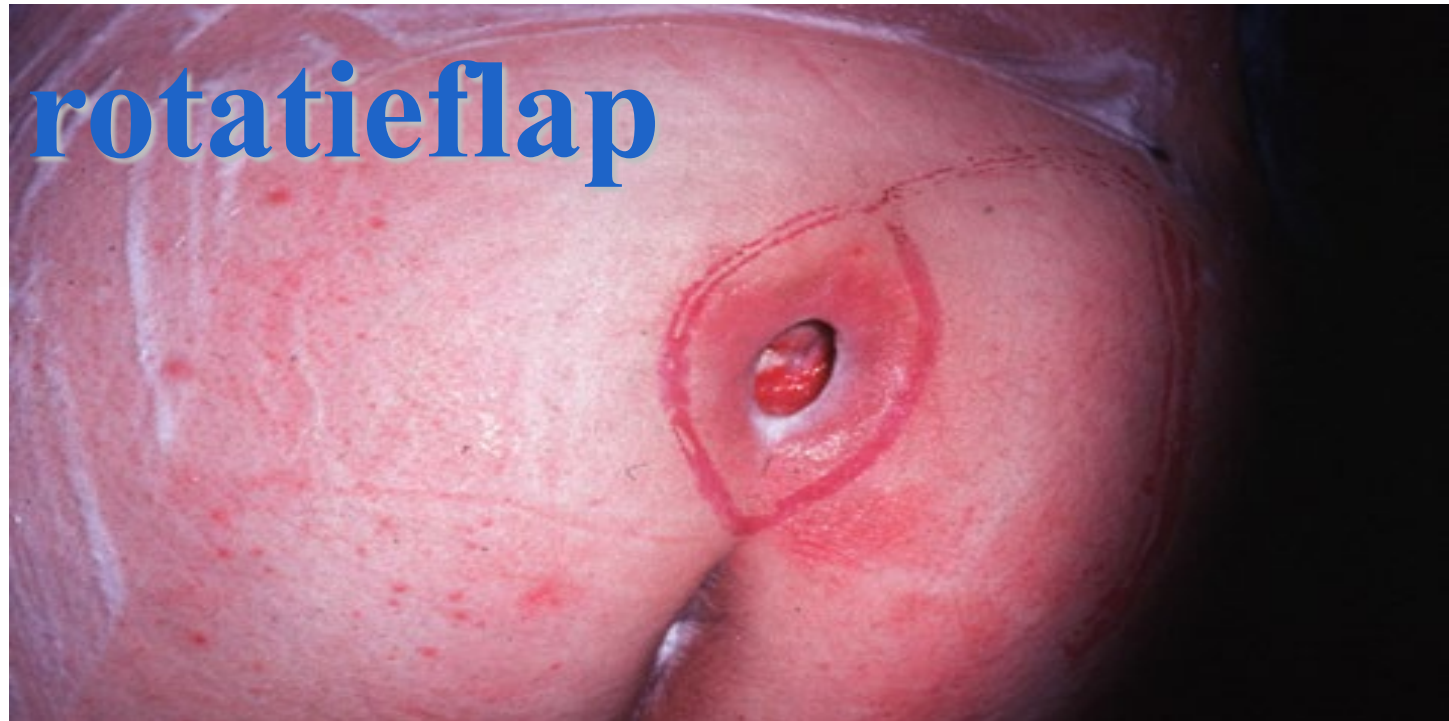

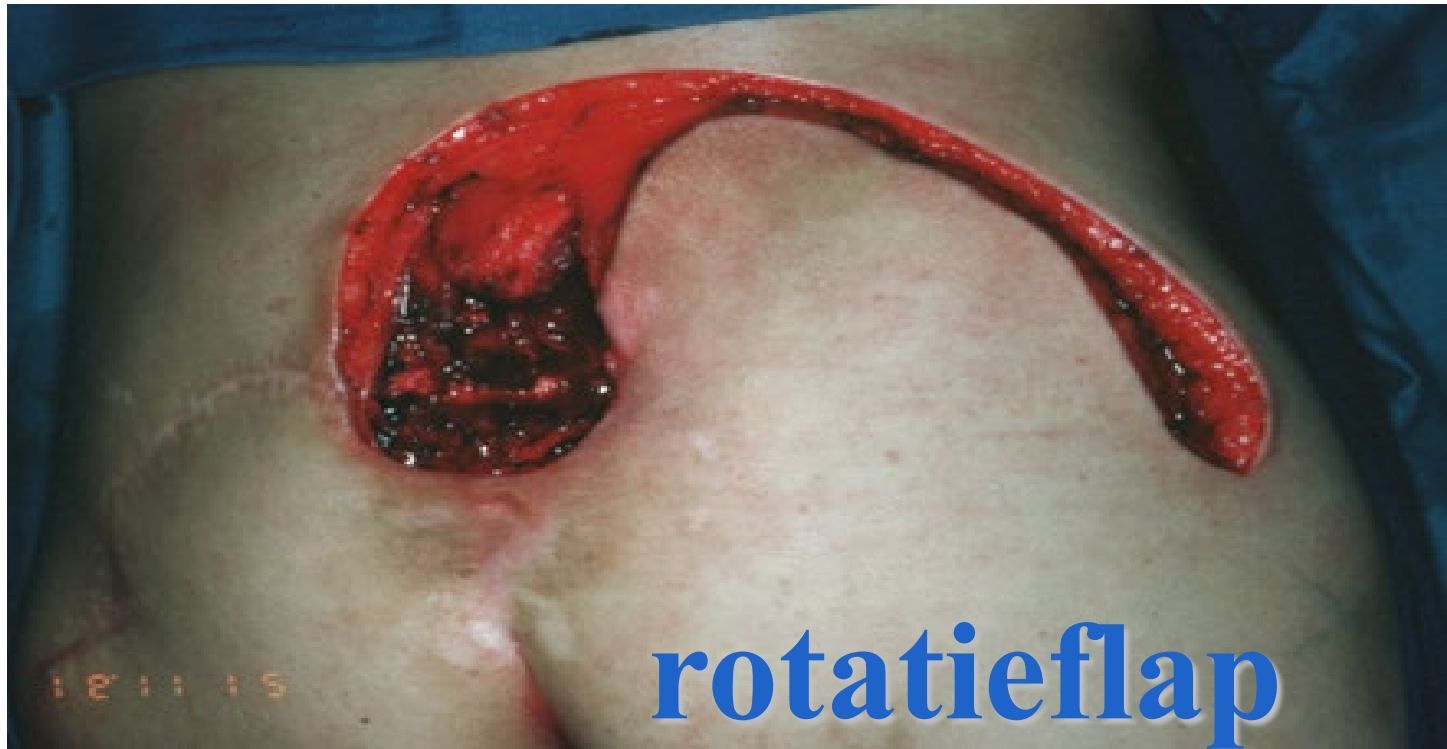

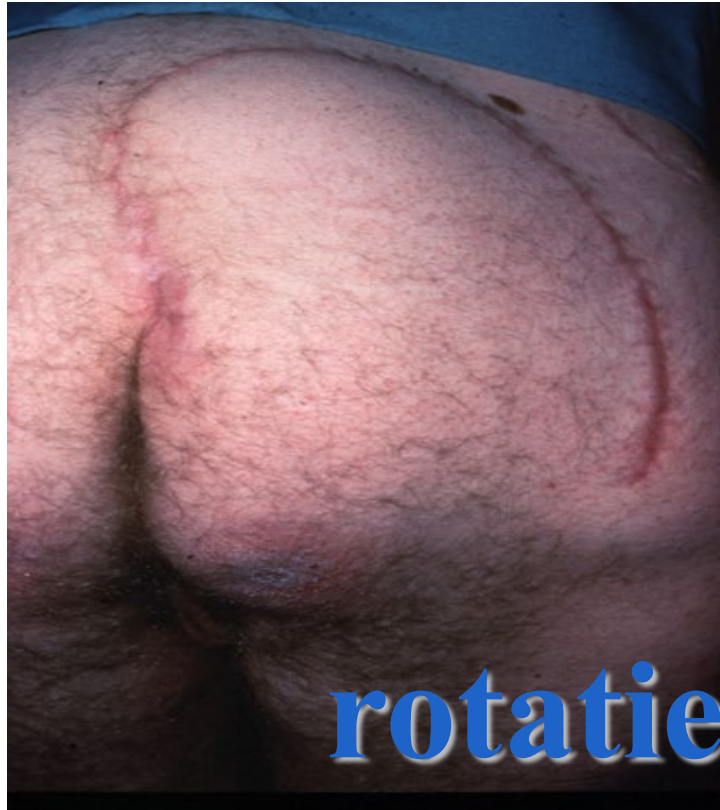

rotatieflap

Hoe worden weefsels getransplanteerd?

2. Als gesteeld transplant

= GESTEELDE FLAP

- Huidflap (random/axial)

WILLEKEURIGE FLAPPEN

- Rotatieflap

- Z-plastiek

Z-plastiek





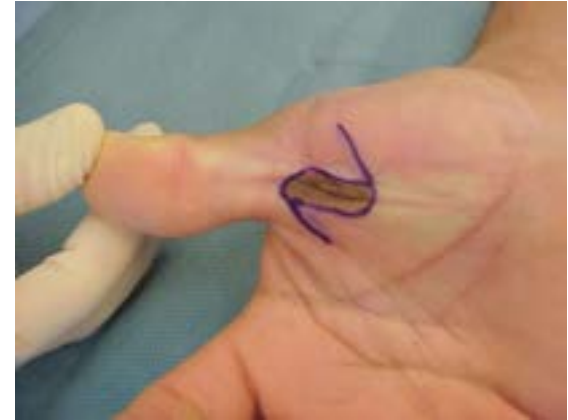

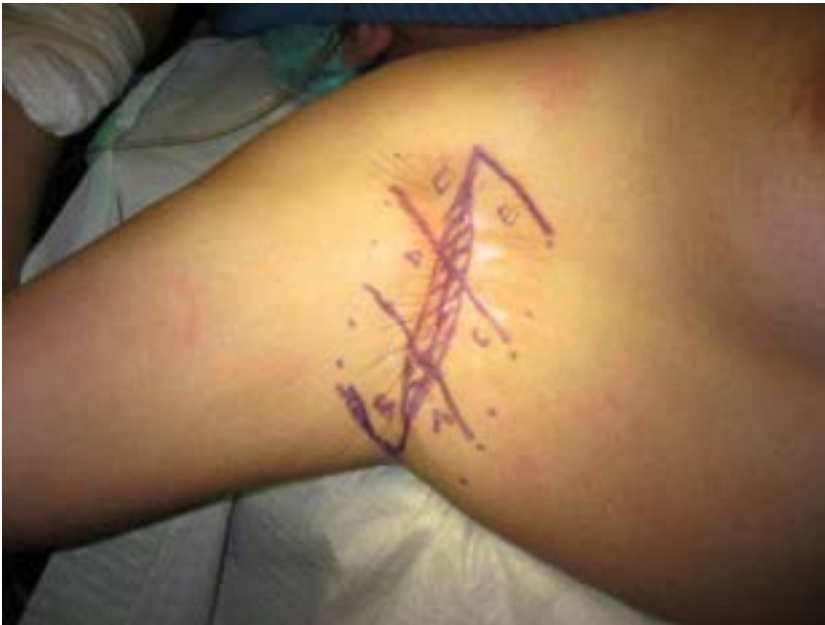

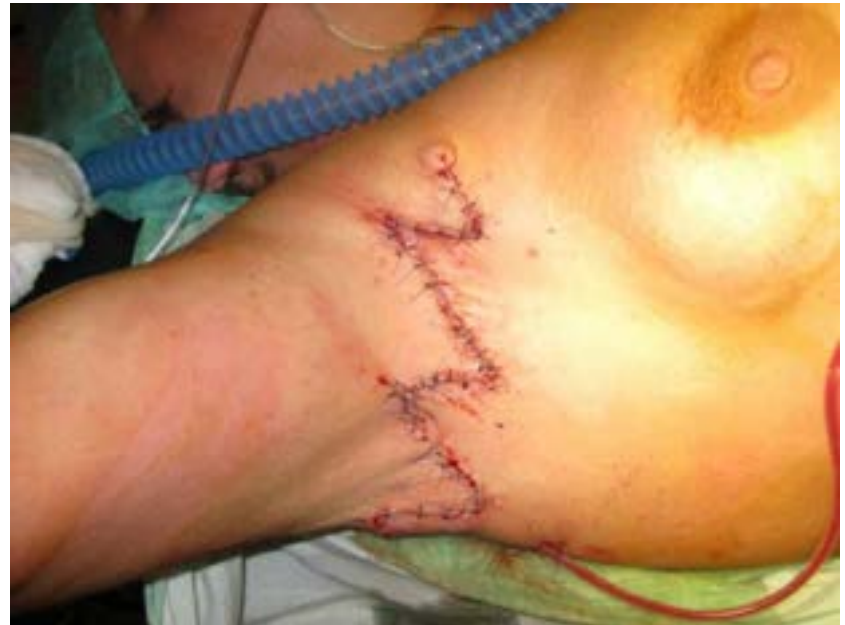

Hoe worden weefsels getransplanteerd?

2. Als gesteeld transplant

= **GESTEELDE FLAP**

- Huidflap (random/axial)

WILLEKEURIGE FLAPPEN

AXIALE FLAPPEN

- Voorhoofdsflap



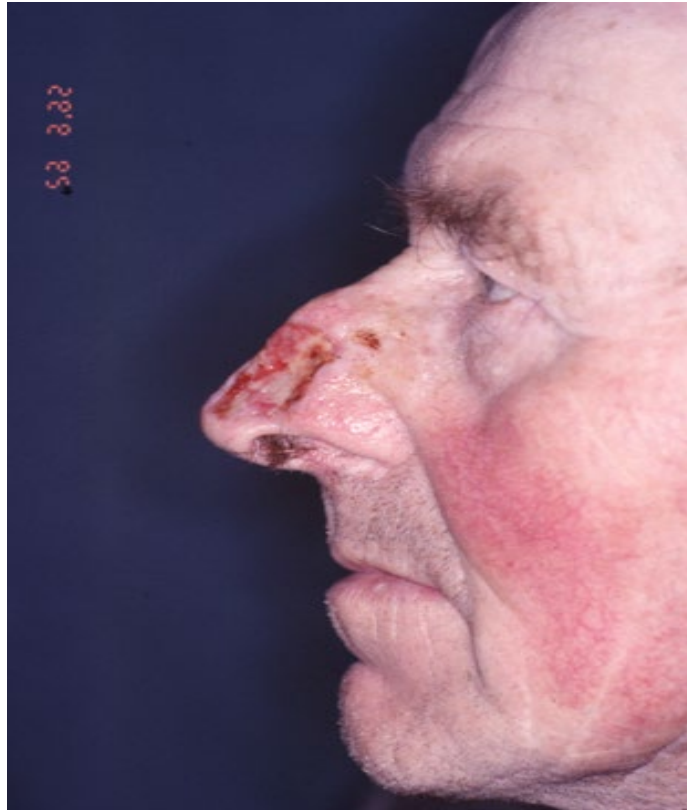

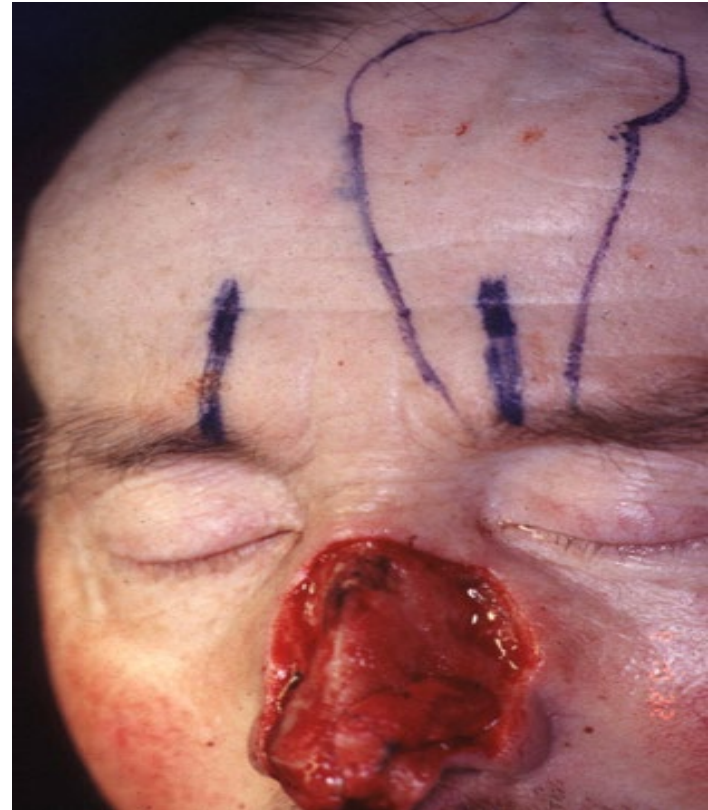

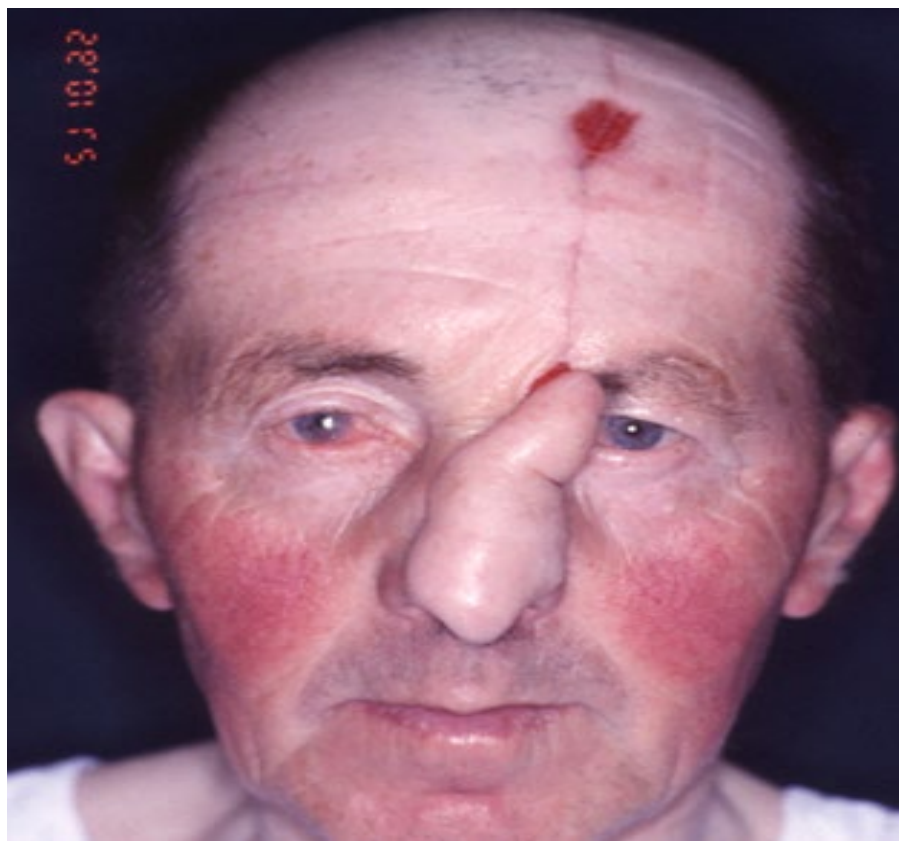

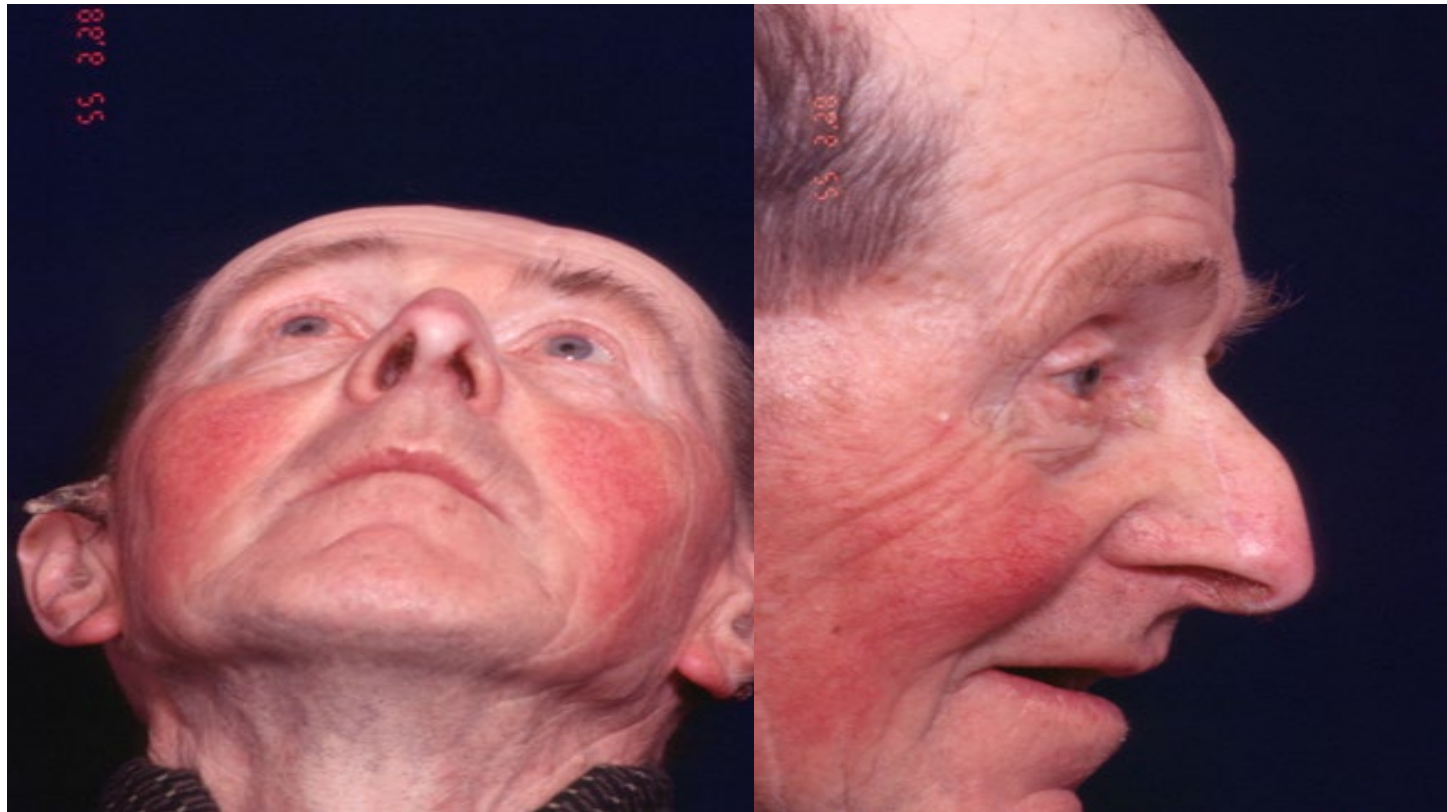

Hoe worden weefsels getransplanteerd?

3. Als vrij transplant met
microsutura der bloedvaten
= VRIJE FLAP

DIEaP flap



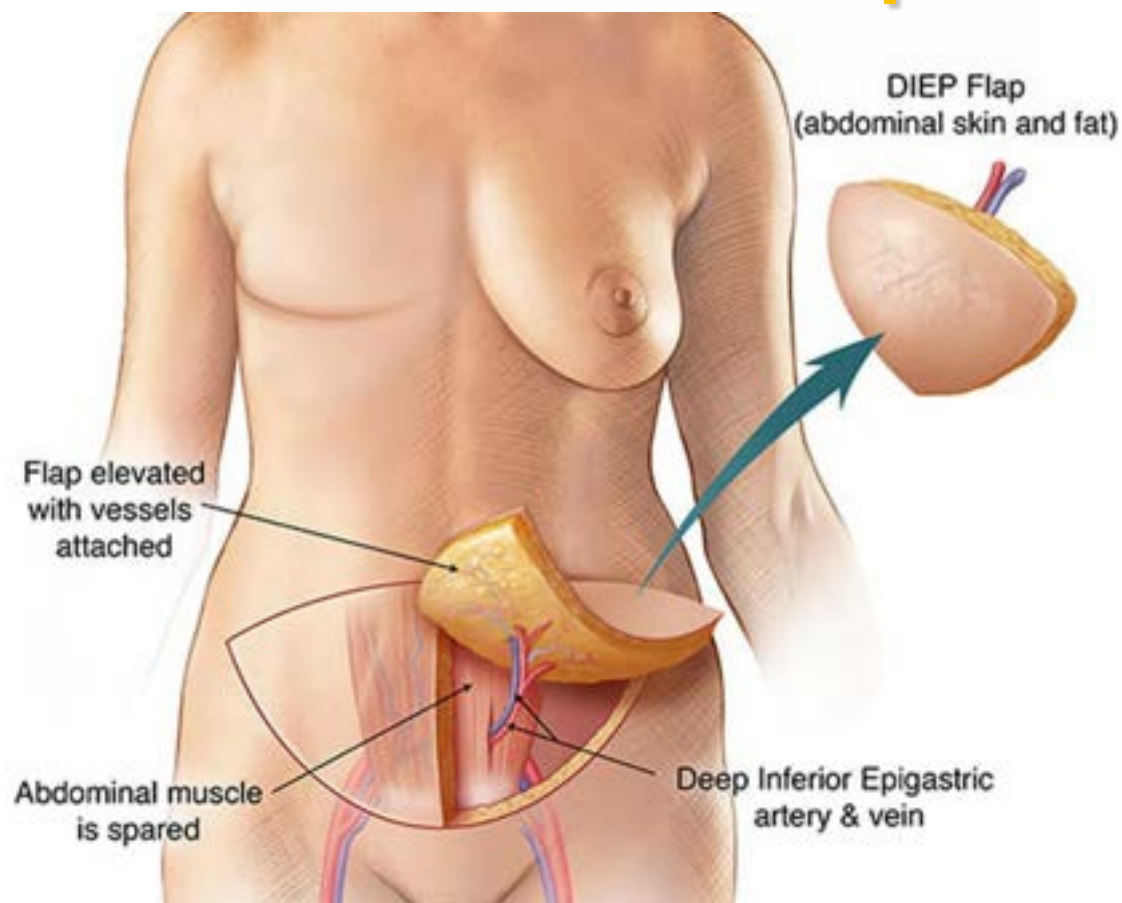

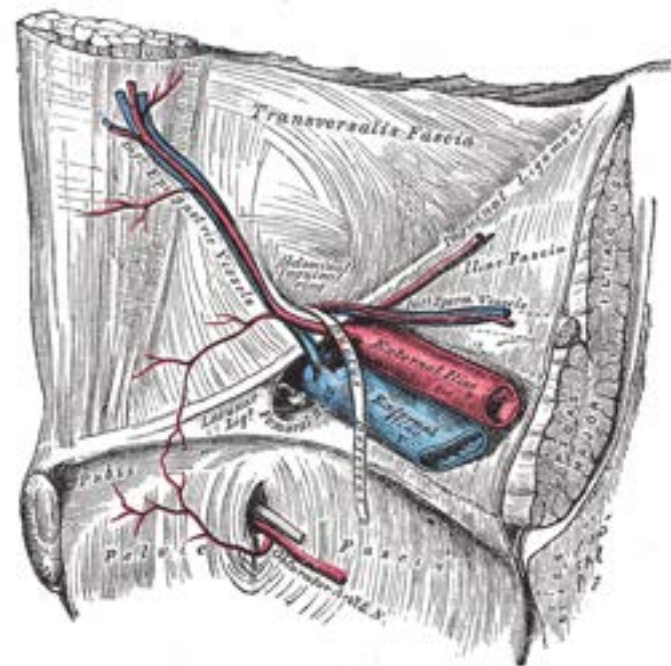

(uni) DIEaP flap



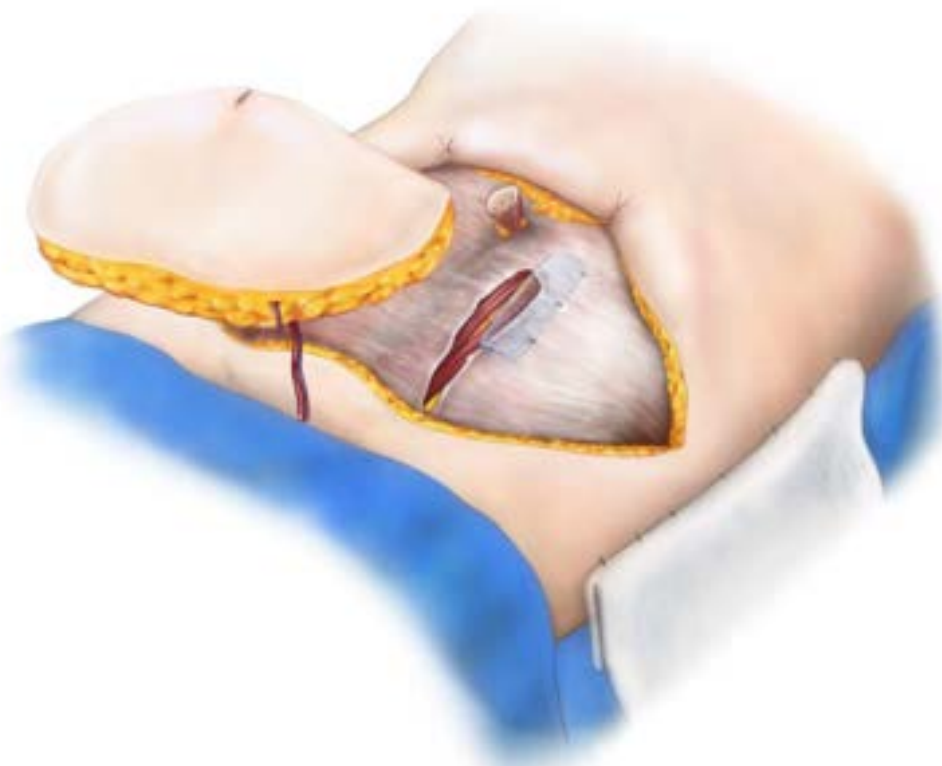

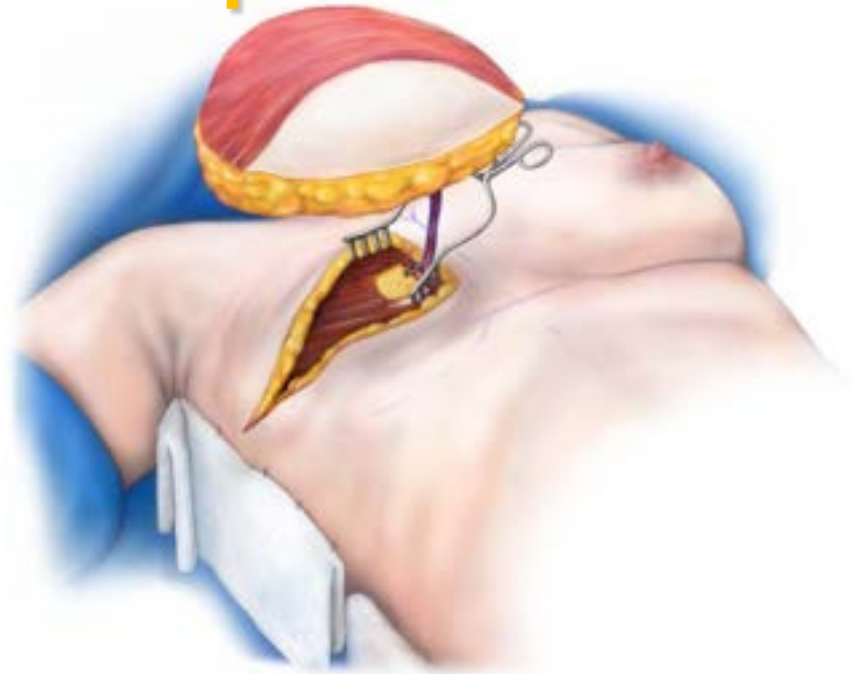

(uni) DIEaP flap



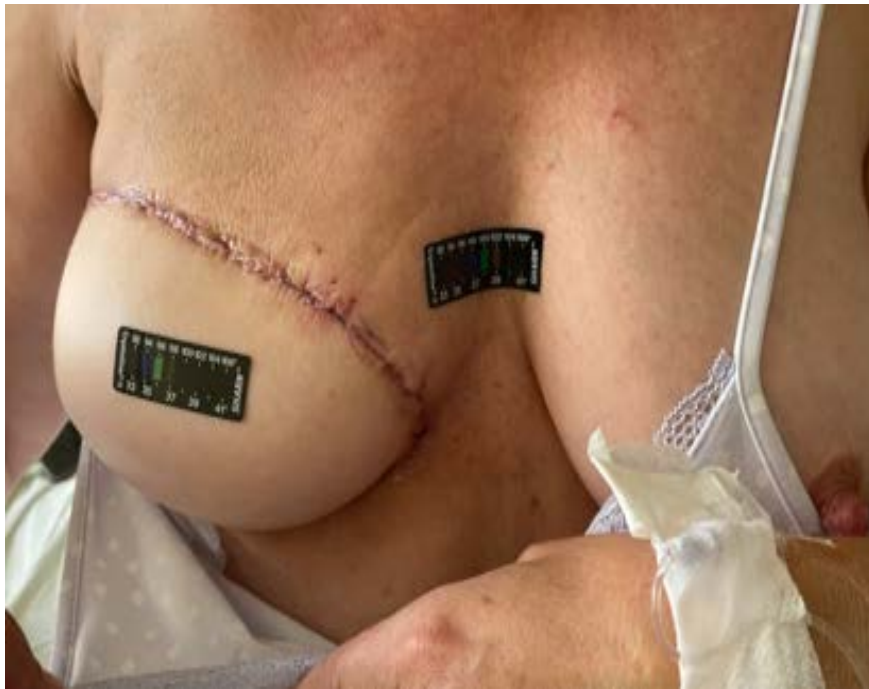

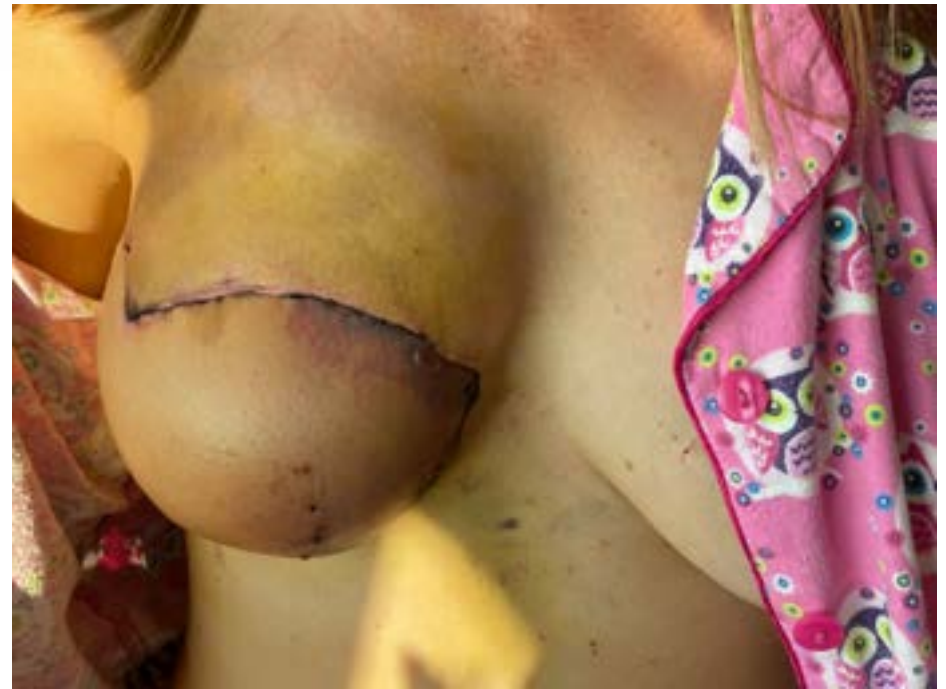

Ziekenhuis/vleesetende bacterie ?!

- “Ziekenhuisbacterie” : MRSA
- “Vleesetende bacterie” : Necrotizerende fasciitis

Case Report

- 69 year old female
- PMH : Hep C, depression
- No trauma or regional infection
- Progressive swelling & necrosis of eyelids









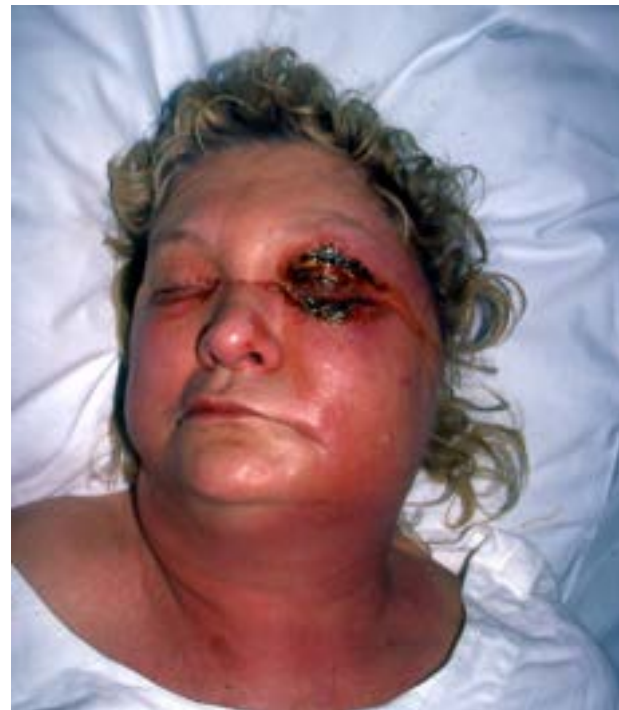

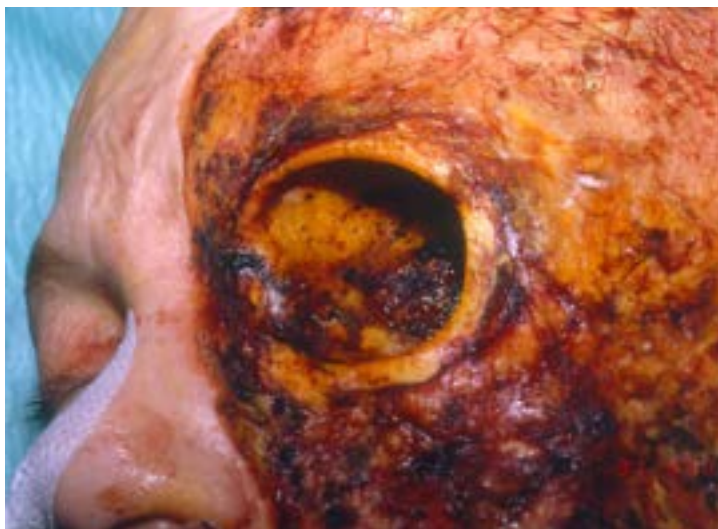

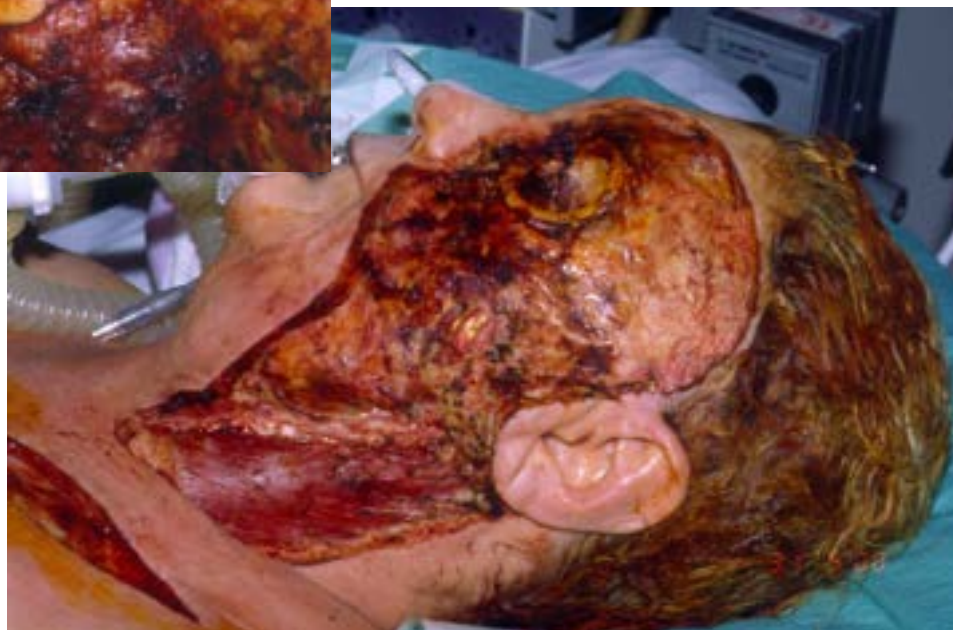

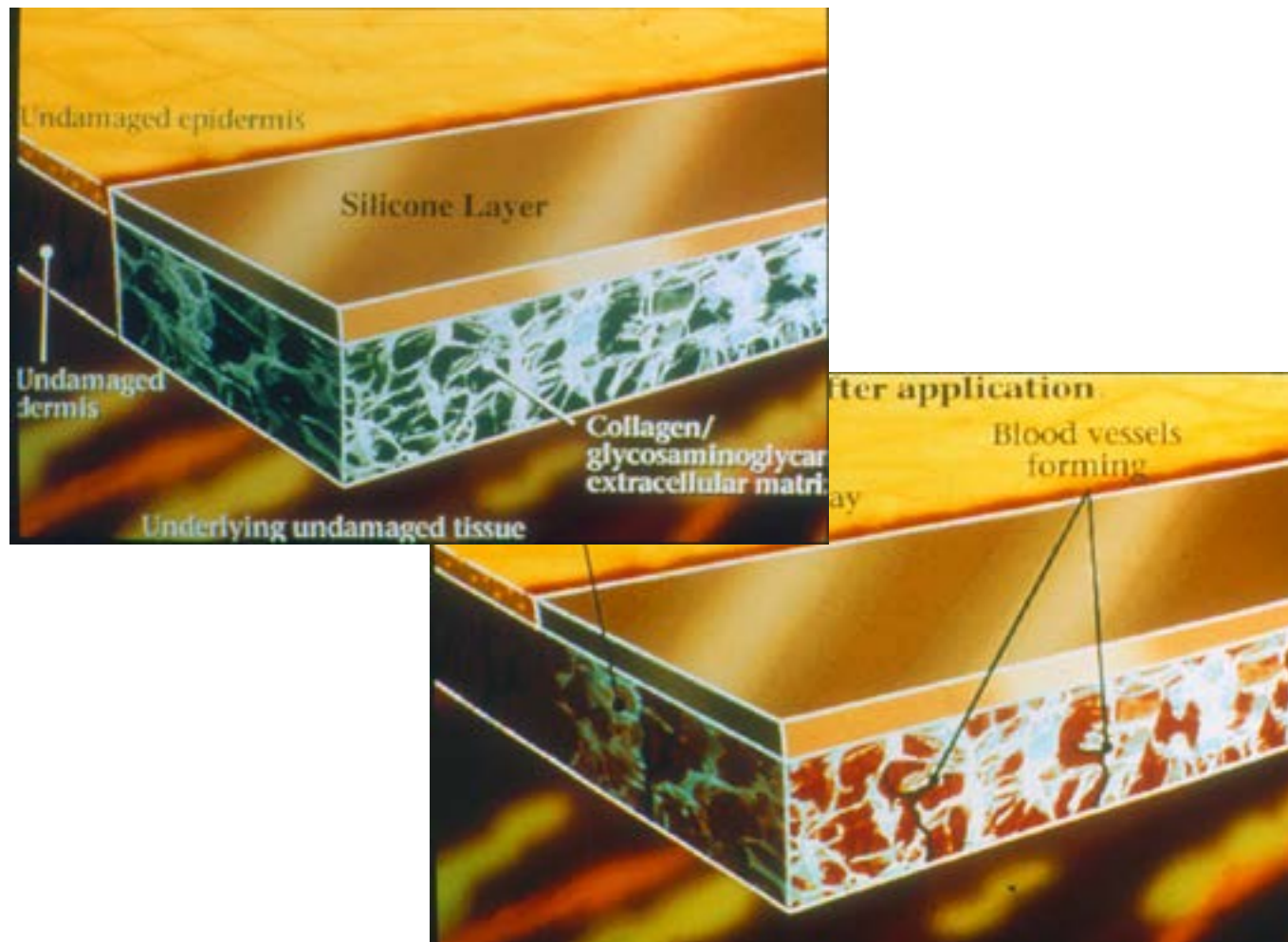

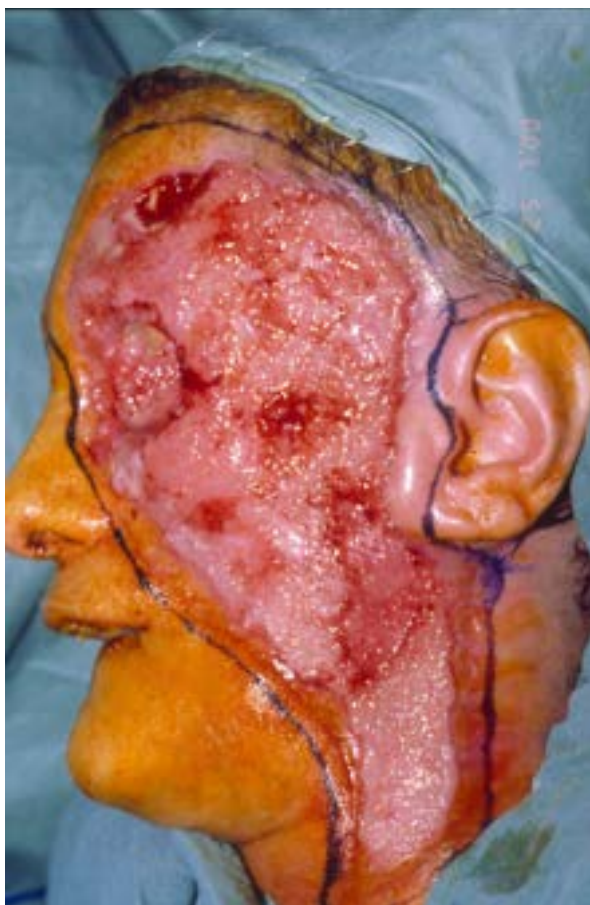

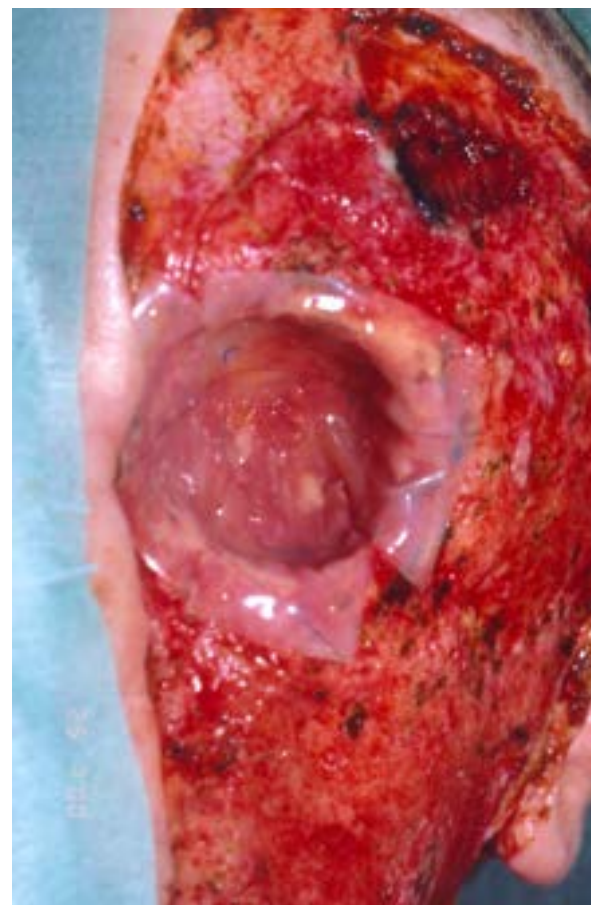

7 months

- No hypertrophy nor contraction
- Ocular epithesis
- Left facial paralysis : cheiloplasty

